GOLI RAJAMOULI 10/12/2021 14:14:05

50 Years Male SRINIVASA HEART CENTRE,HNK,WGL.

Rate	75
RR	800
PR	138
QRSD	89
QT	368
QTcB	411
QTcF	396
--AXIS--	
P	69
QRS	7
T	55

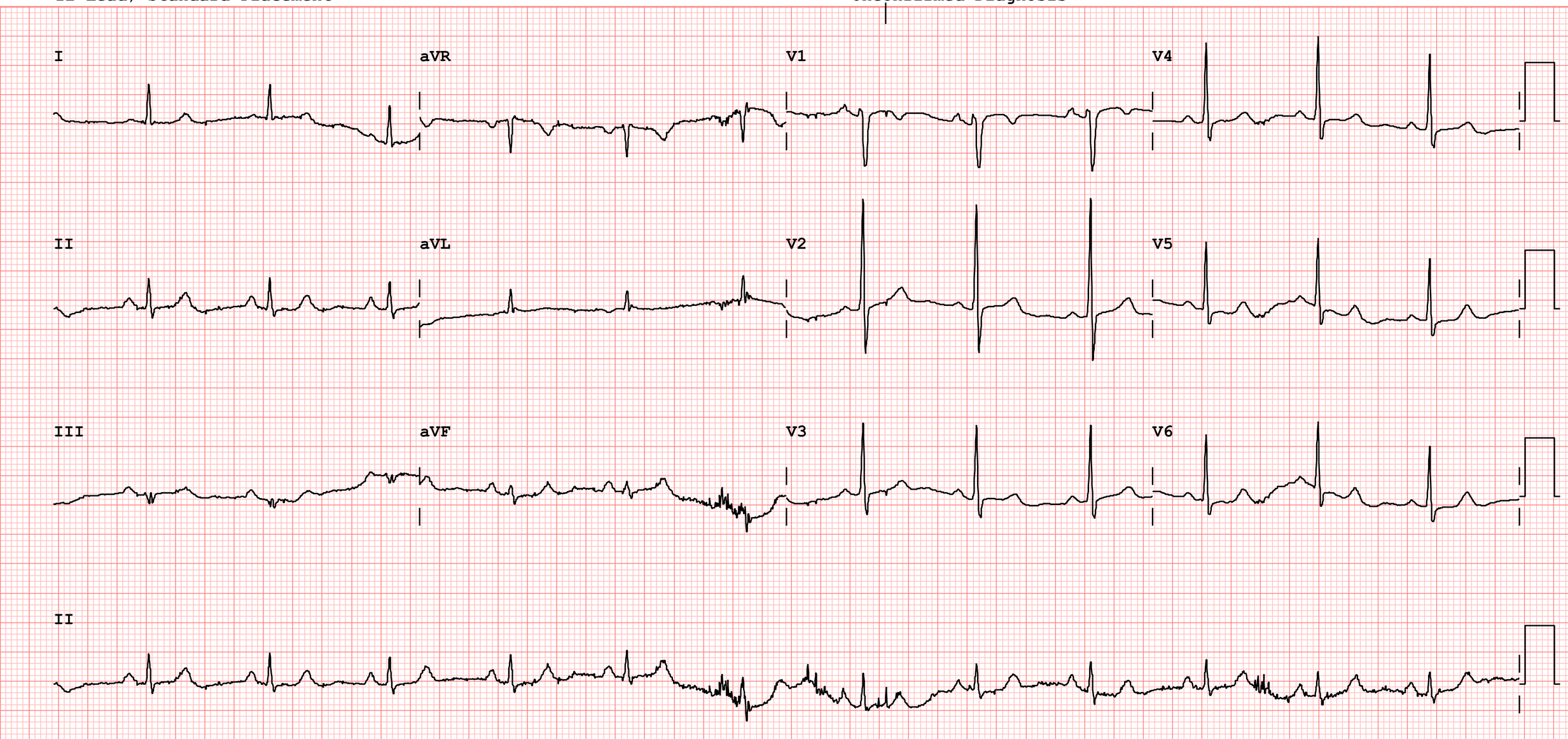
. SINUS RHYTHM.....normal P axis, V-rate 50- 99

. ABNORMAL R-WAVE PROGRESSION, EARLY TRANSITION.....QRS area>0 in V2

- OTHERWISE NORMAL ECG -

12 Lead; Standard Placement

Unconfirmed Diagnosis



Device: Speed: 25 mm/sec Limb: 10 mm/mV Chest: 10.0 mm/mV F 60~ 0.15-150 Hz 100B CL P?